Great vessels of the body and blood supply of head and neck

Anatomy department
Beni-suef university

Arch of aorta

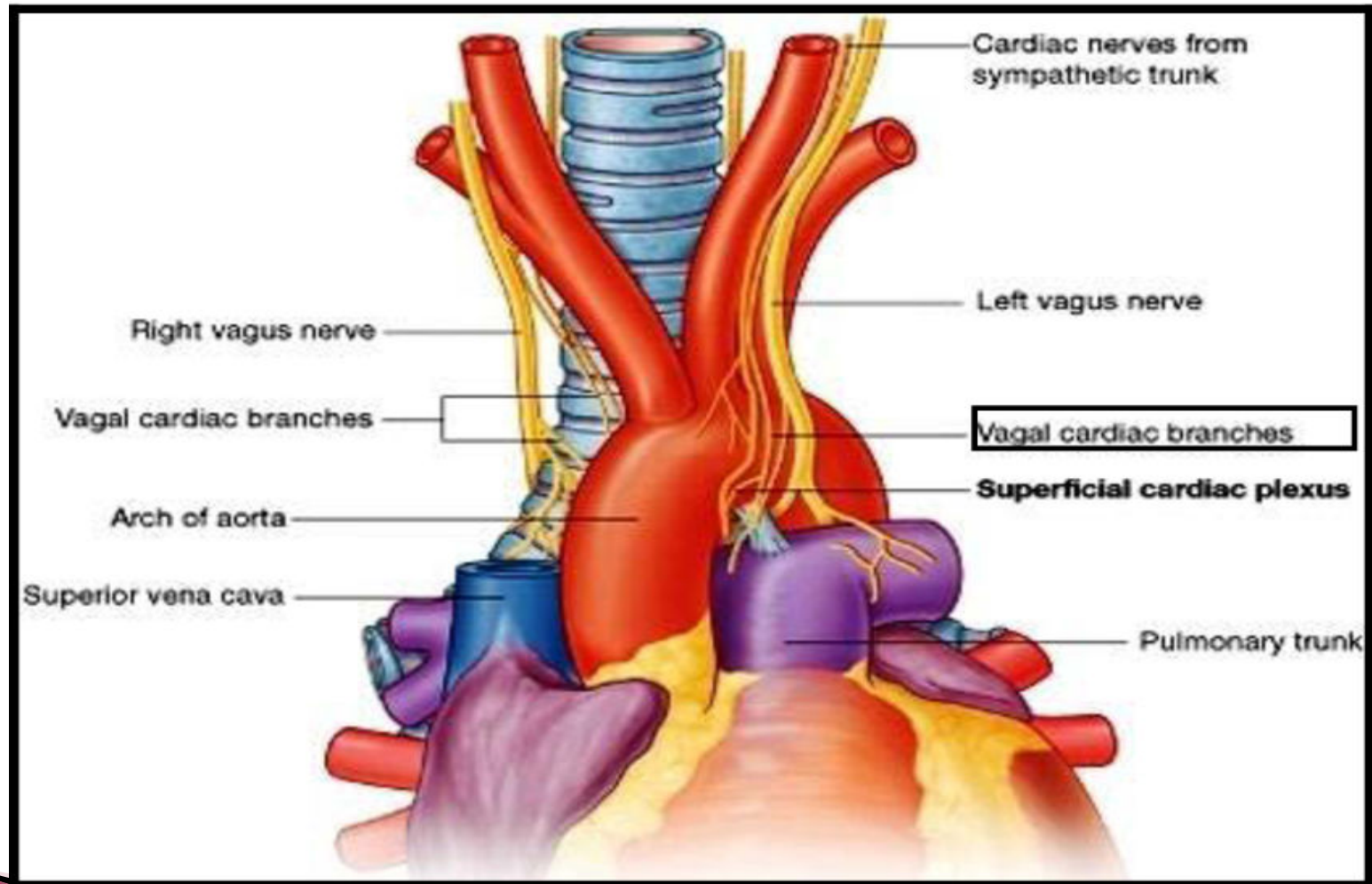

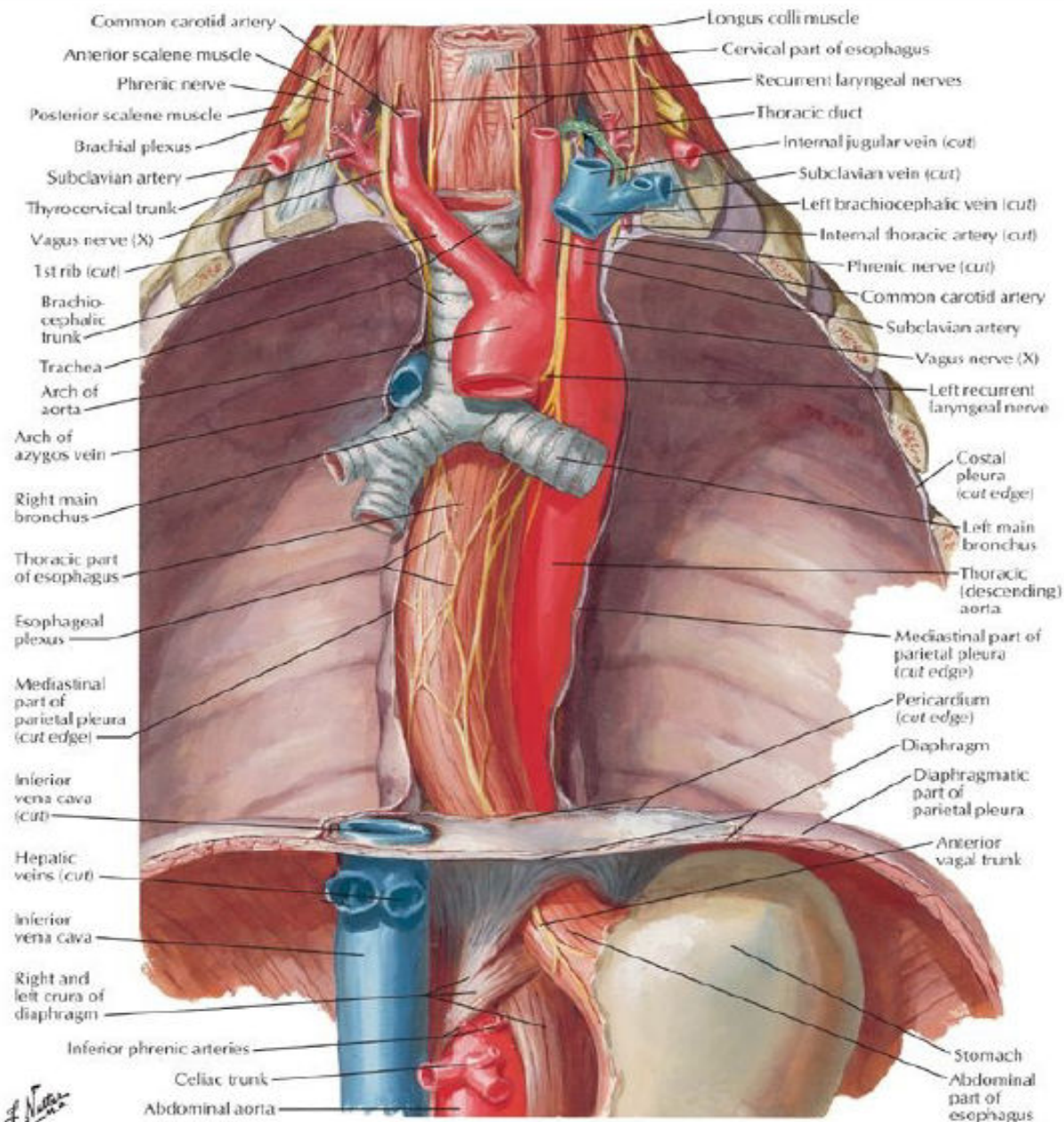

(Plate 226 Esophagus In Situ)

Subclavian Artery

Right Anterior Dissection

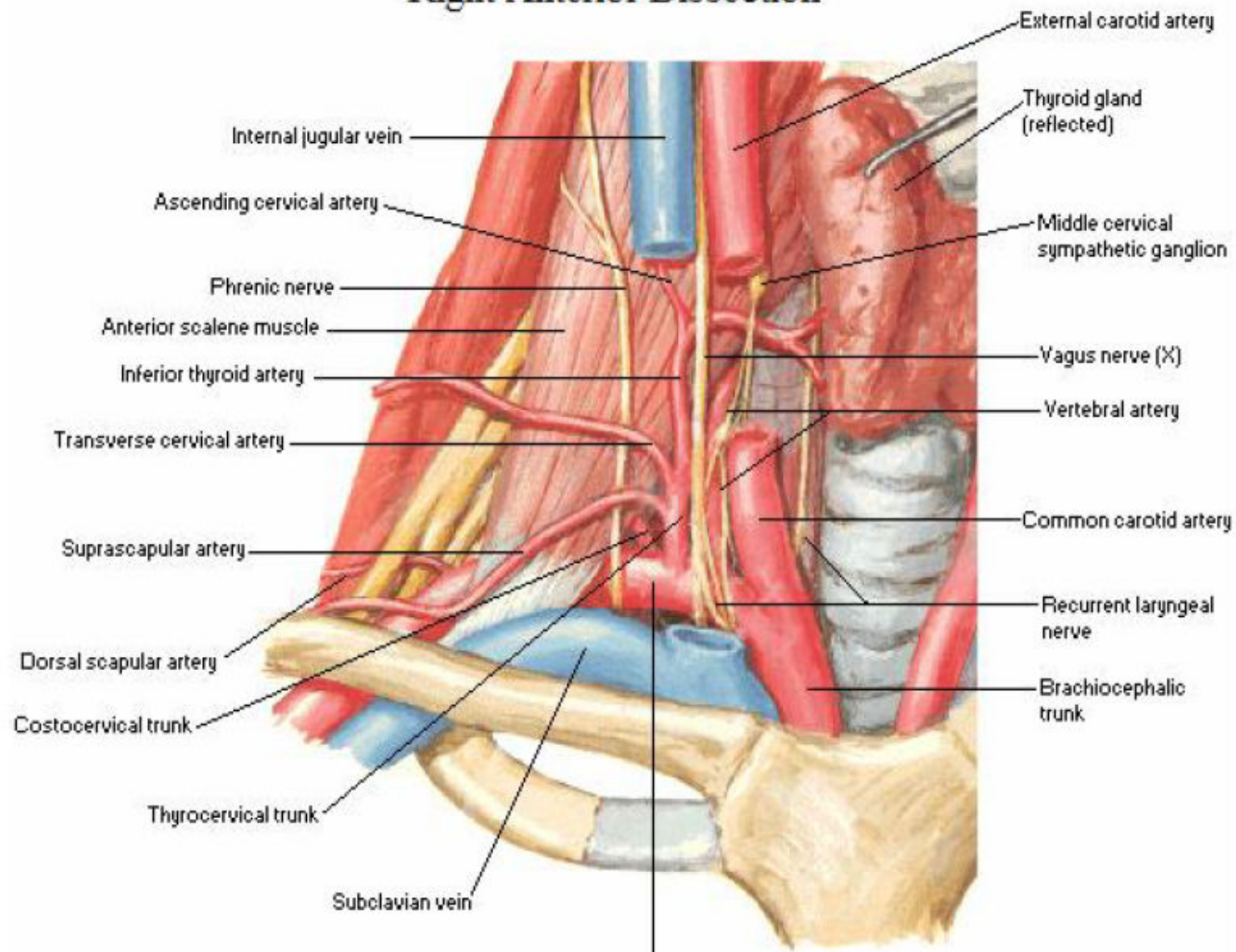

External and internal carotids





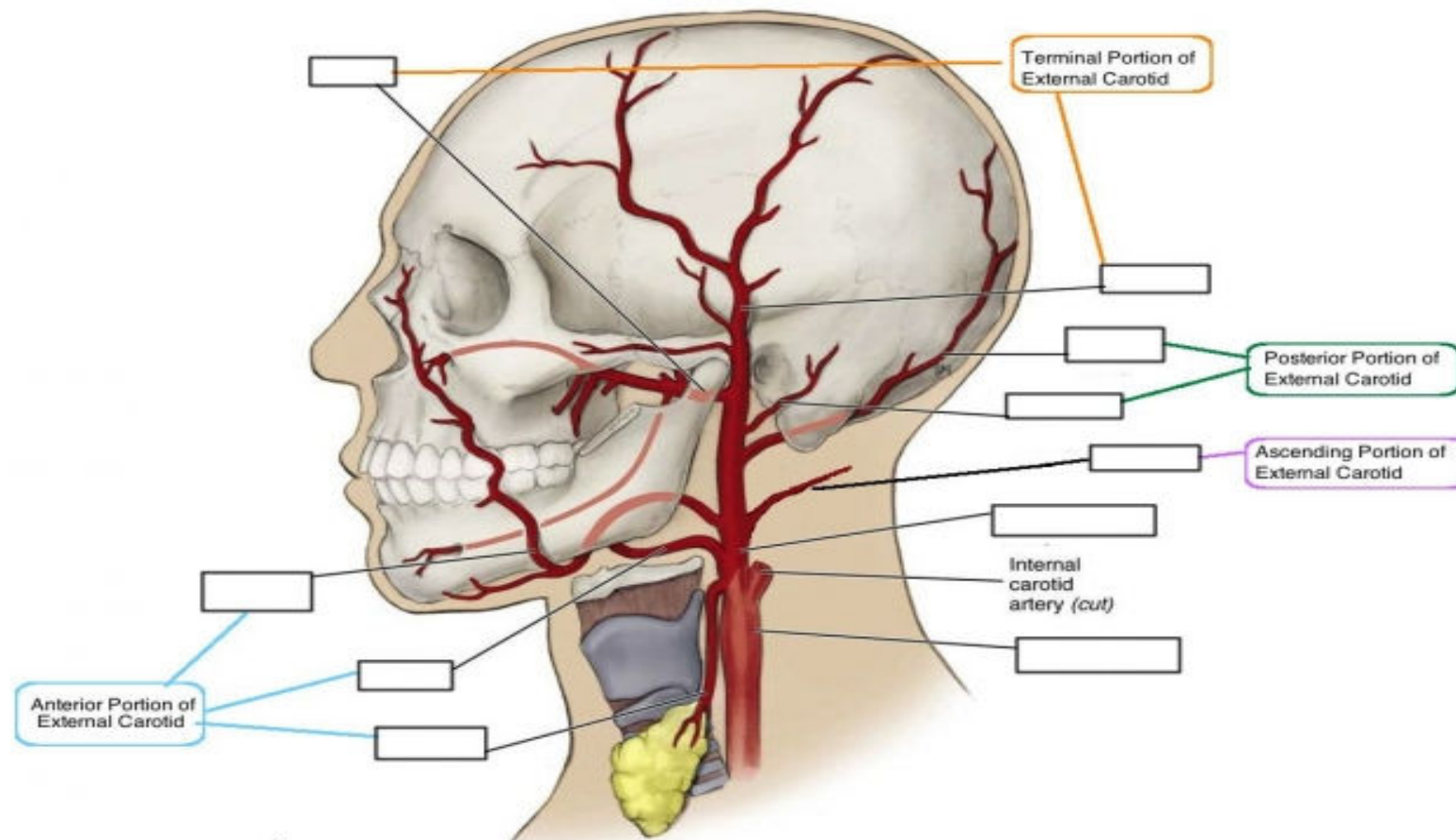

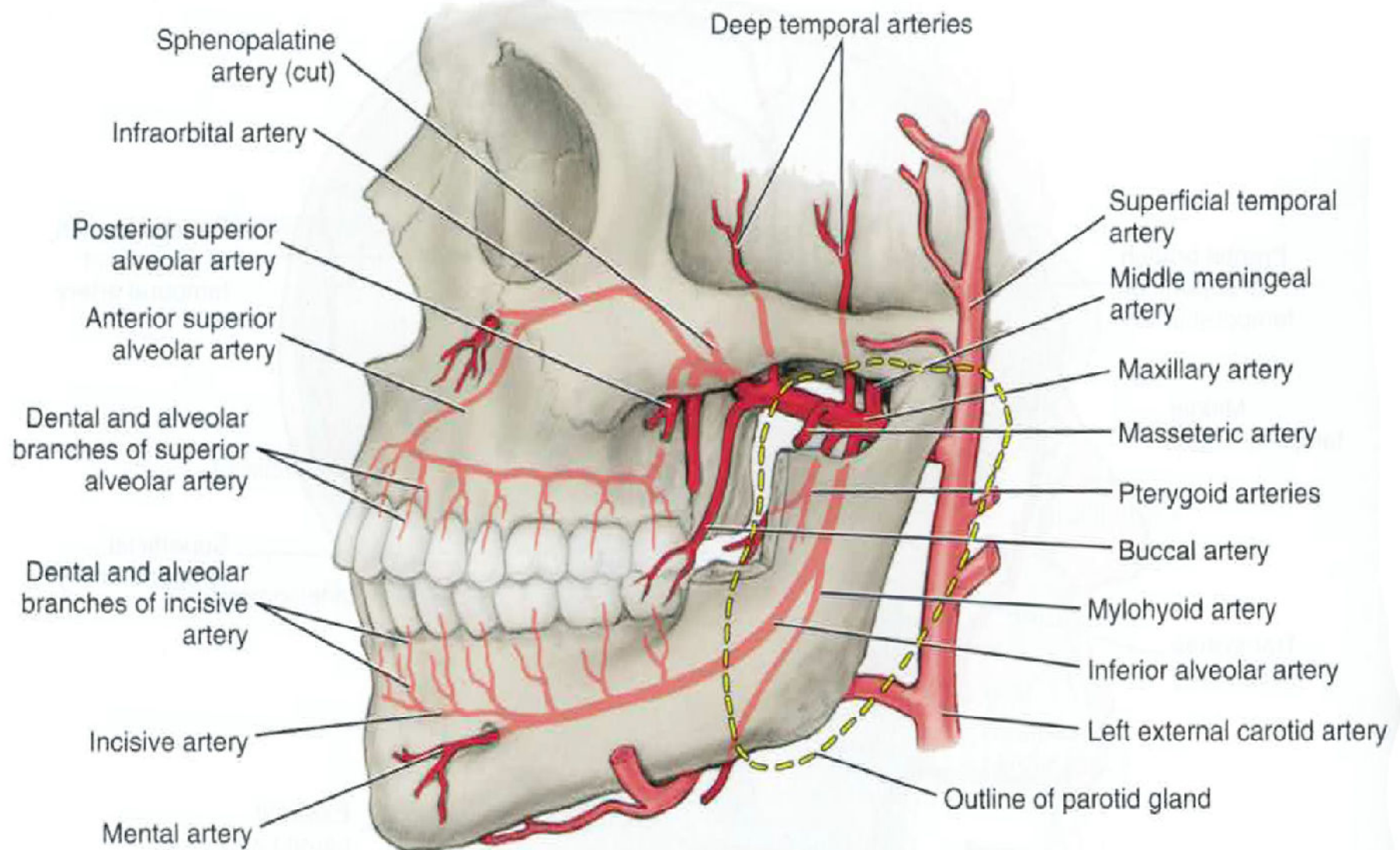

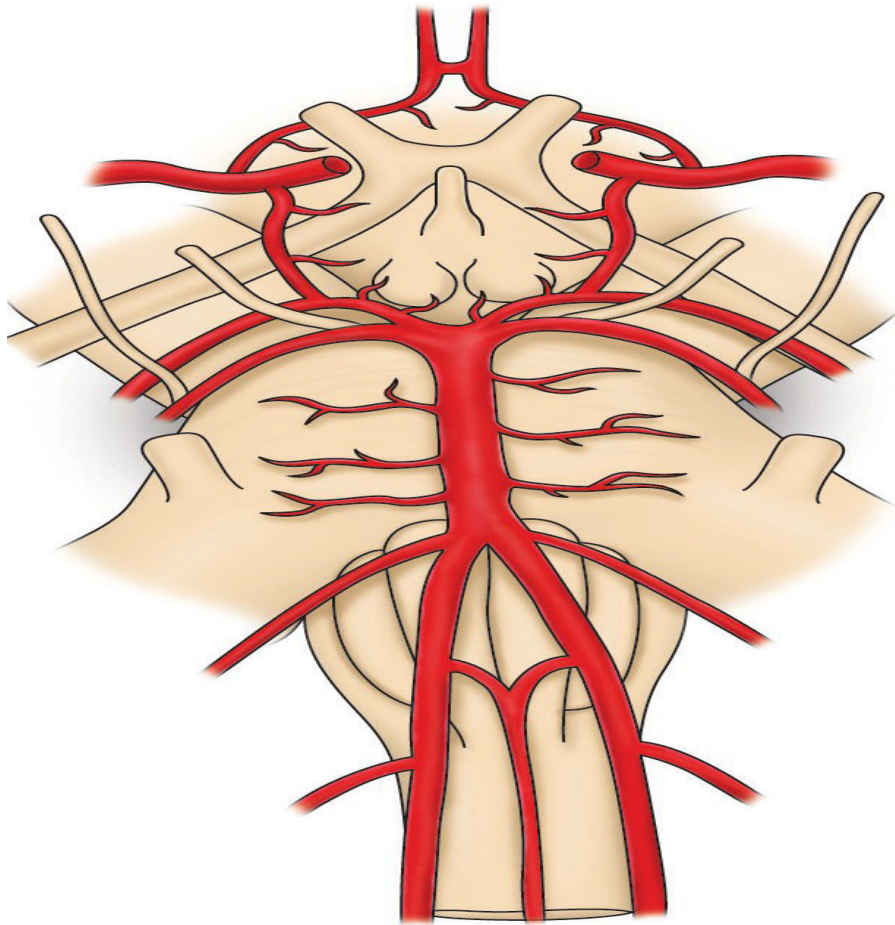

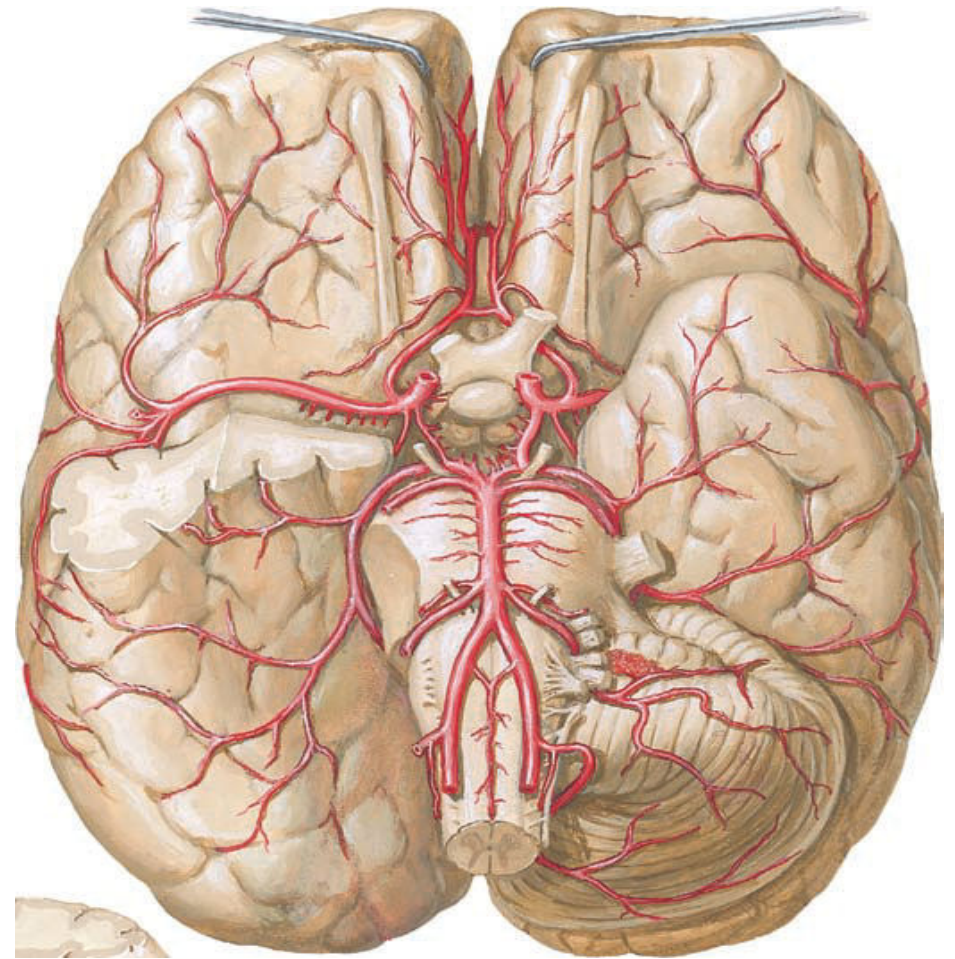

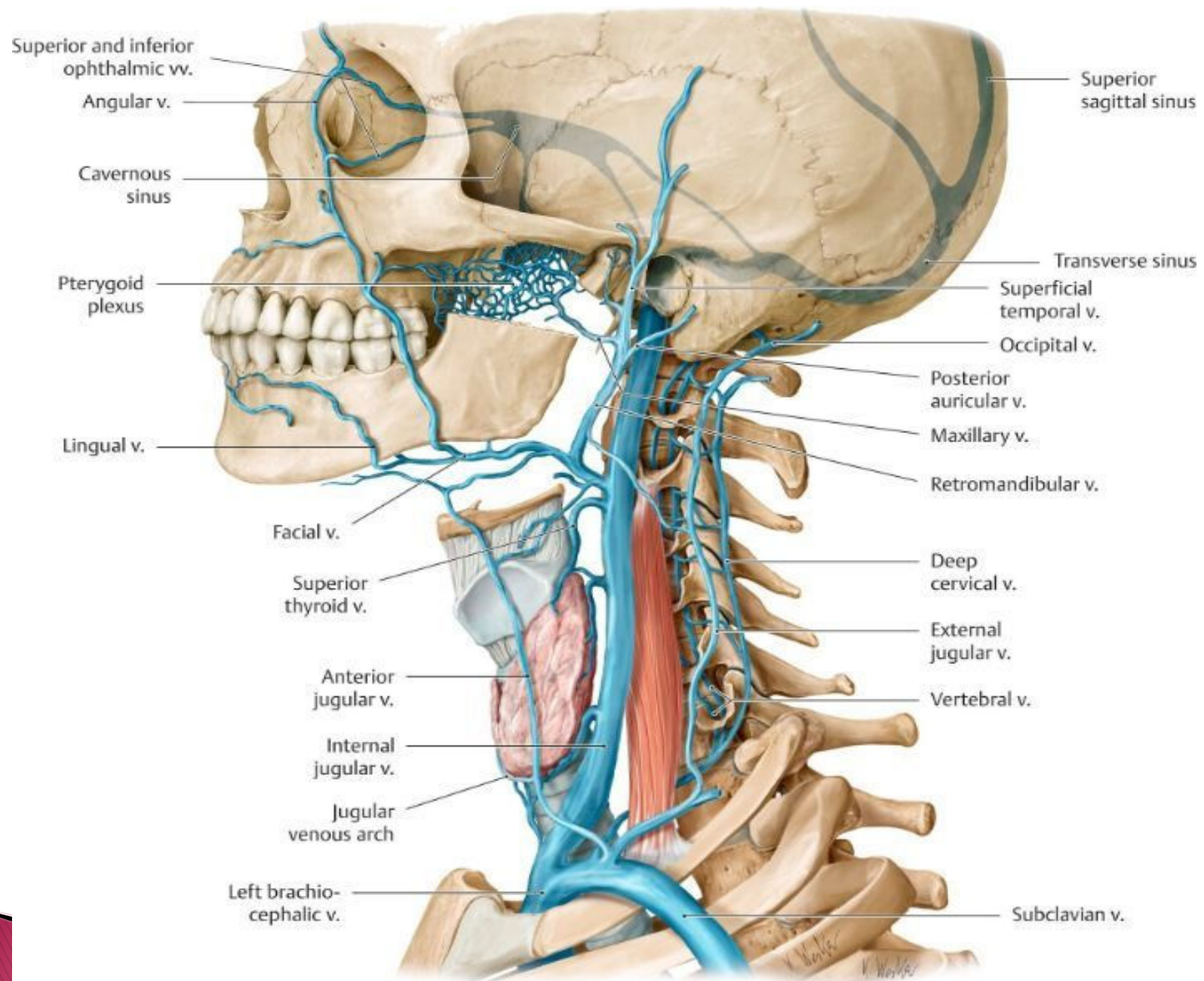

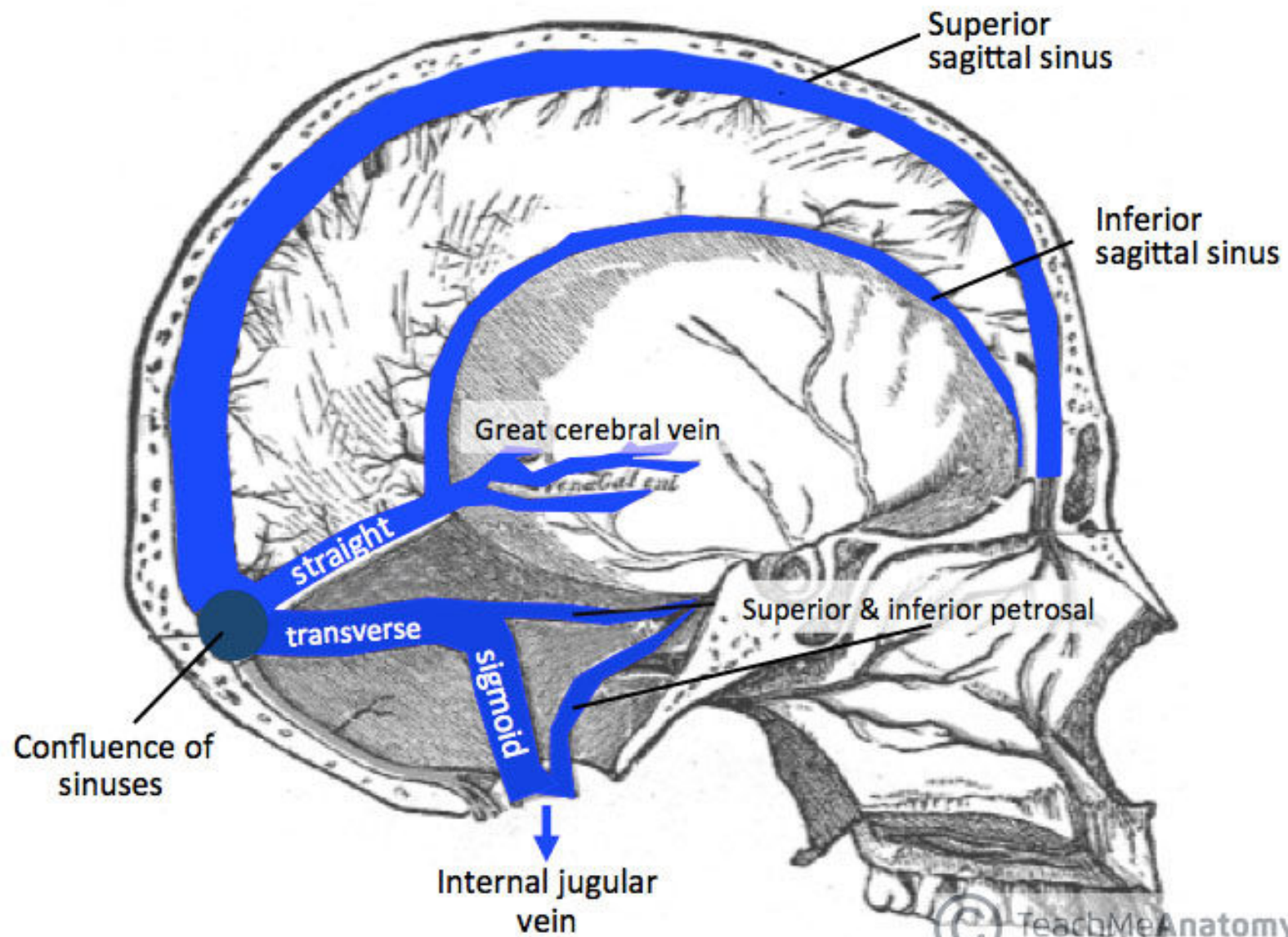

The external carotid artery is surrounded by which gland?

- A. Parotid.
- B. Thyroid.
- C. Parathyroid.
- D. Sublingual.
- E. Submandibular.



The brachiocephalic vein is formed when which vein unites with the subclavian?

- A. Facial.
- B. Lingual.
- C. Pharyngeal.
- D. Internal jugular.
- E. External jugular.



Which is a branch of the external carotid artery?

- A. Vertebral.
- B. Costocervical.
- C. Thyrocervical.
- D. Internal thoracic artery.
- E. Superior thyroid.



Thank you

